# Muscles of the Pelvic Floor - Female perineum

Name : Shruti Verma(37) &  
Om Vishwakarma (38)  
Periodic no. 6  
Anatomy model



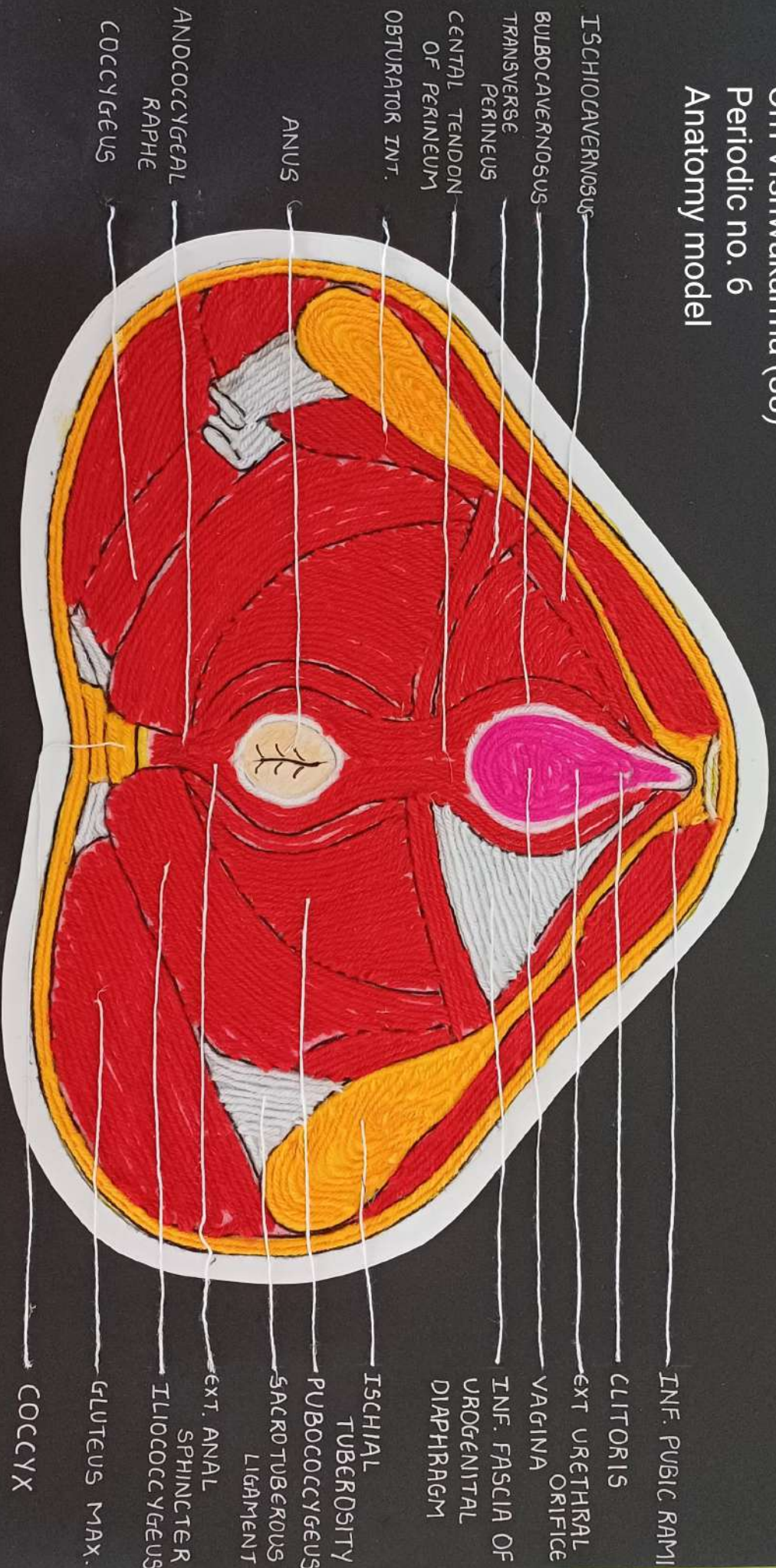

ISCHIOCAVERNOSUS  
BULBOCAVERNOSUS  
TRANSVERSE PERINEUS  
CENTRAL TENDON OF PERINEUM  
OBTURATOR INT.

ANUS  
ANDROCCYGEAL RAPHE  
COCCYGEUS

INF. PUBIC RAMI  
CLITORIS  
EXT URETHRAL ORIFICE  
VAGINA  
INF. FASCIA OF UROGENITAL DIAPHRAGM

ISCHIAL TUBEROSITY  
PUBOCOCCYGEUS  
SACROTUBEROUS LIGAMENT  
EXT. ANAL SPHINCTER  
ILIOCOCCYGEUS  
GLUTEUS MAX.  
COCCYX

BY  
-SHRUTI VERMA (37)  
-OM VISHWAKARMA (38)